Anatomy of the Heart

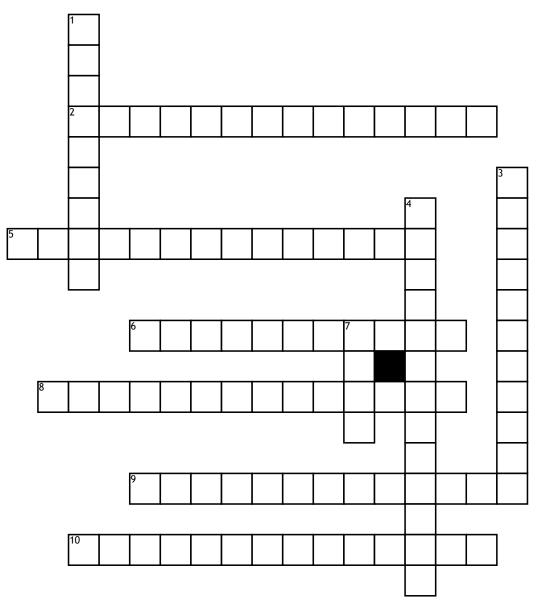

<u>Across</u>

2. the _____ encloses the heart and has two layers

5. which wall is thinner, the right ventricle or left ventricle?

6. the _____ is located at the junction of the ventricle and the ascending aorta

8. carries blood from the lungs to the left atrium:

9. a large venous space that carries **7.** what blood from the veins to the right atrium: heart?

10. the ______ appears as three small cusps between the right ventricle and the pulmonary trunk

<u>Down</u>

1. what muscle is inferior to the heart?

3. the _____ is a thin oval depression in the atrial wall

4. the _____ extends to the apex of the heart

7. what is the pointed end of the heart?