# Muscle Cards #1



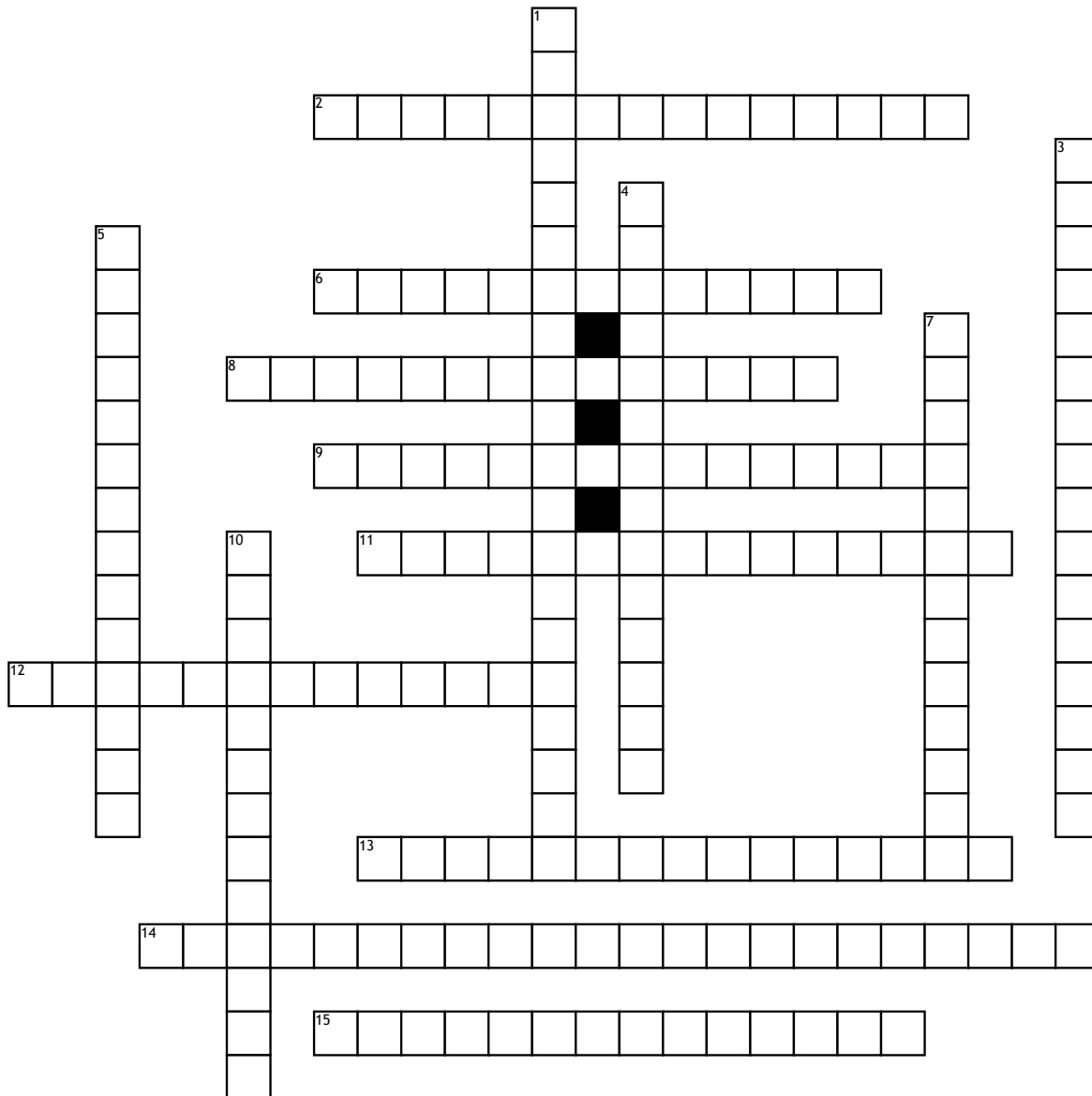

## Across

2. A: abduction of shoulder joint; assist in flexion and internal rotation

6. N: suprascapular, C5,6; B: suprascapular artery

8. I: tubercle at the apex of spine of scapula

9. A: unilateral: lateral flexion and ipsilateral rotation of the neck

11. I: medial border of the scapula, between superior angle and root of spine

12. A: adduction, elevation, downward rotation of scapula

13. N: Thoracodorsal, C6,7,8; B: Thoracodorsal vessels

14. I: Base of the distal phalanx of great toe

15. A: everts foot; assists plantarflexion of the ankle

## Down

1. O: lower 6 rib angles; N: dorsal rami C8-T6

3. N: long thoracic C5,6,7; O: outer surface of upper 8 or 9 ribs

4. I: posterior surface of the olecranon process of the ulna

5. O: Ischial tuberosity by the tendon common with biceps femoris long head

7. I: lesser tubercle of the humerus and shoulder joint capsule

10. A: deep line of pull for extension of neck; fine control of OA and AA joints and proprioception