Name:	Date:
-------	-------

Radiography

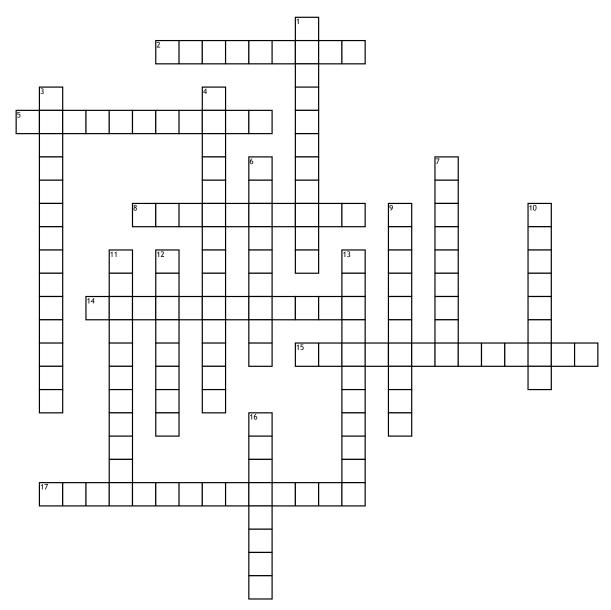

Across

- 2. cause is unexposed
- **5.** cause is incorrect placement of the central beam
- **8.** cause is too little vertical angulation
- **14.** cause is movement
- **15.** controls darkness
- **17.** cause is too much vertical angulation

Down

- 1. cause is bending the film too much to compensate for difficult placement
- **3.** cause is exposing to the same film twice
- **4.** cause is not placing the film down far enough on the mandibular or not high enough on the maxillary
- **6.** cause is exposed to white light
- 7. cause is underexposed

- **9.** What X-ray shows the entire tooth and surrounding area
- **10.** What X-ray shows the entire arch on one film
- 11. controls contrast
- 12. cause is overexposed
- **13.** cause is incorrect horizontal angulation
- **16.** What X-ray shows the crown portion of both the upper and lower teeth?