Shoulder Anatomy



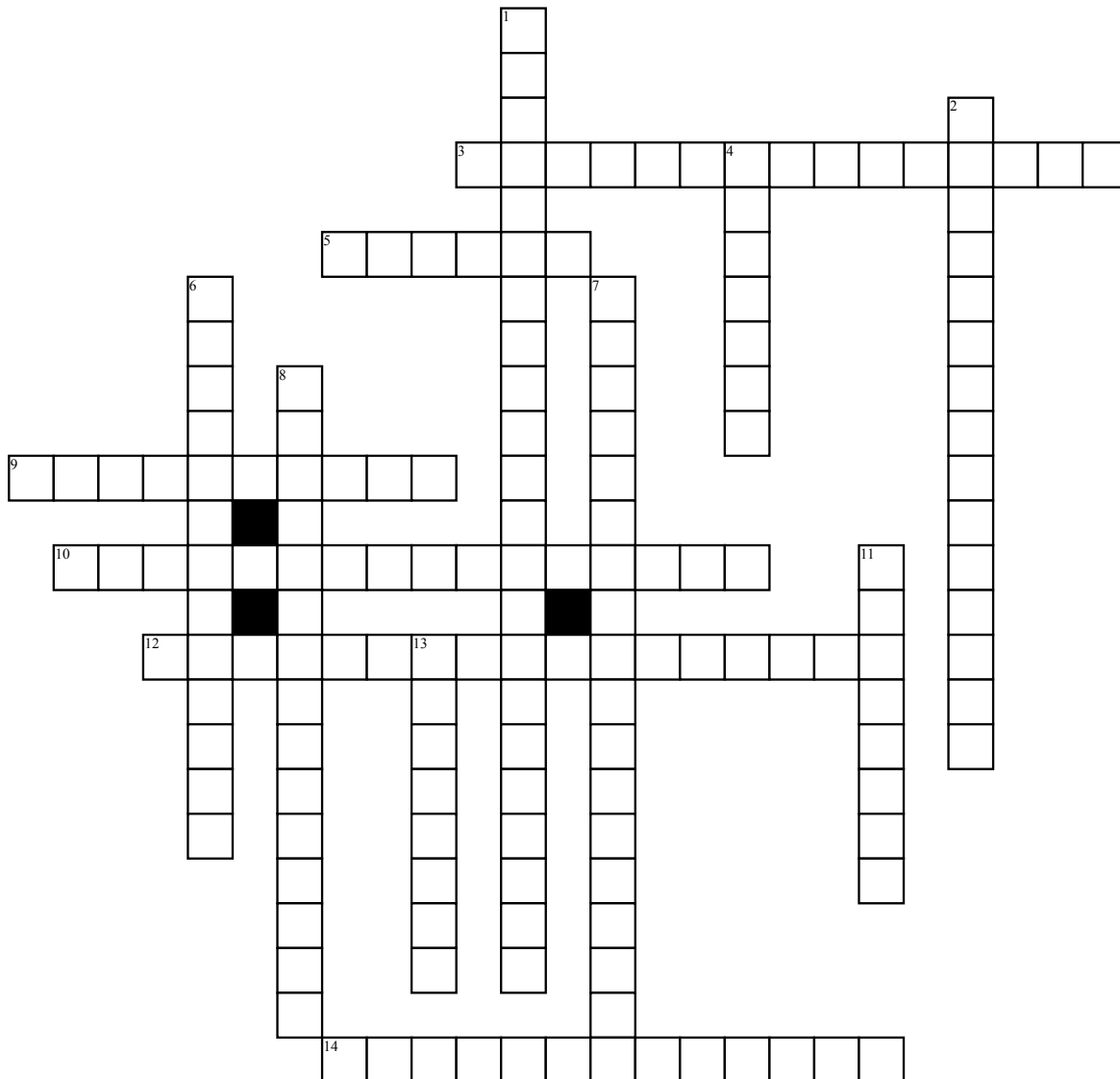

Across

3. The muscle that adducts and medially rotates the humerus

5. The medial 2 thirds of the clavicle.... Anteriorly

9. This muscles distal attachment is on the inferior surface of middle third of clavicle

10. The muscles that keeps the scapula against the thoracic wall during push ups

12. The spine of the scapula divides the scapula into the supraspinous fossa and....

14. Paralysis of the serratus anterior causes what deformity

Down

1. What rotator cuff injury is common in older people

2. The muscle that raises the arm during climbing

4. To test the infraspinatus, a person flexes the elbow and.... the arm

6. The deltoid is innervated by which nerve

7. The SITS muscles of the shoulder are also known as the....

8. This muscles distal attachment is the medial border of scapula superior to root of scapular spine

11. The shoulder consists of the scapula and....

13. The shoulder girdle is also known as the.... girdle