UNSOUNDNESS AND BLEMISHES

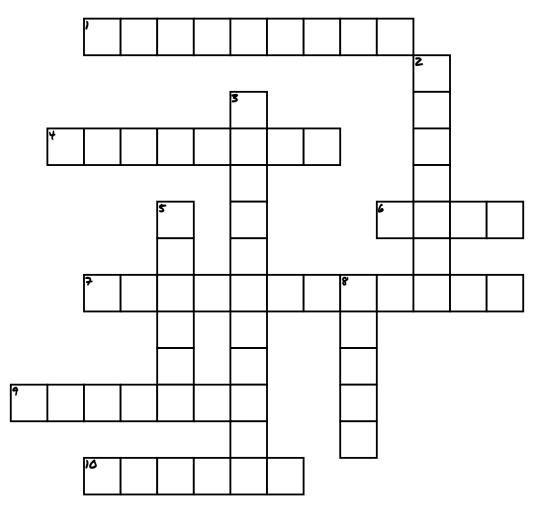

<u>Across</u>

WARD BANK

). FIRM FLUID SWELLINGS ON OR NEAR THE FETLOCKS DUE TO THE JOINT CAPSULE BEING STRETCHED WITH EXTRA JOINT FLUIDHED

4. FORM OF ARTHRITIS IN THE BONES OF THE PASTERN

6. THICKENING OF THE LIGAMENT WHICH RUNS ALONG THE BACK OF THE HOCK

7. Split in the side of the foot extending up from the ground

9. STIFLE OCCASIONALLY LOCKS DUE TO A LOOSE LIGAMENT AND POOR CONFORMATION

10. A CALCIFIED LUMP

<u>Down</u>

2 DEEP INFECTION OF THE WITHERS

3. Injury to the flexor tendon and to the tendon sheath

- S. INFECTION BENEATH THE WHITE LINE
- 8. ABDOMINAL PAIN

FISTULA	QUARTERCRACK	Gravel	SPLINT
WINDPUFFS	STIFLED	Curb	COLIC
RINGBONE	BOWEDTENDON		